



Figure 1a: The circular patch on the skin as a part of the tick-borne disease.



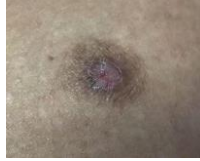

Figure 1b: The circular patch on the skin as a part of the tick-borne disease.



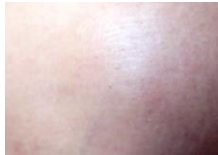

Figure 2: The skin of the patient after treatment of the tick-borne disease showing no symptoms.