



Figure 1: The patient with sty to the lower part of her eye.



Figure 2: The flour of the *Cicer arietinum* used for treatment of an eye.



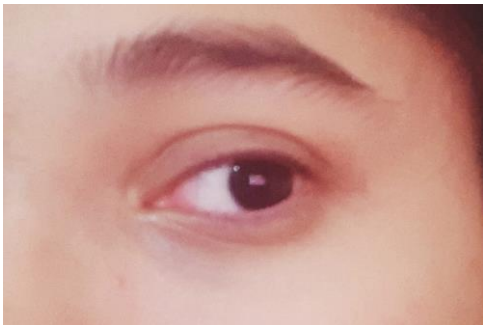

Figure 3: The lower part of the eye of patient recovered from the sty