



Figure 1: The tongue region of the patient with the ulcer before treatment.



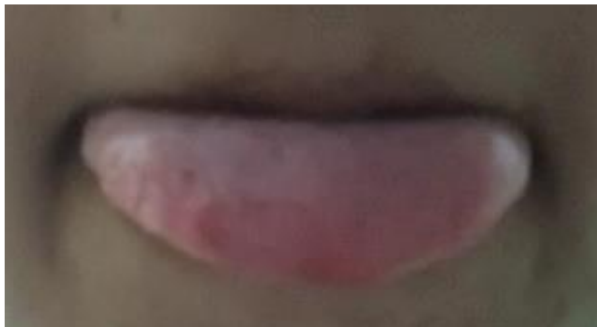

Figure 2: The tongue region of the patient with the ulcer during treatment.



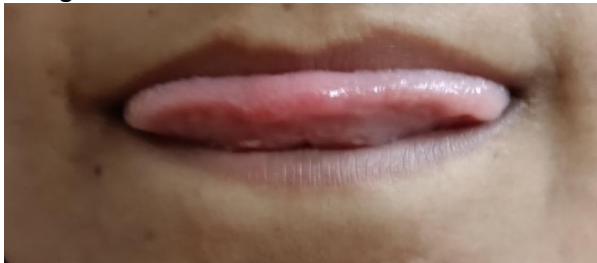

Figure 3: The tongue region of the patient with the ulcer during treatment.