

Pack size	13 gms
Manufacturer	Ringazone Ointment
Composition	Salicylic acid and Dithranol
Treatment	Eczema

Table 1: Pack size, manufacturer, composition and the disease getting treated in relation with Ringozone.



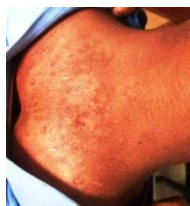

Figure 1: Fungal infection on bottom side of a neck.



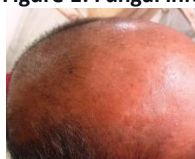

Figure 2a: Fungal infection of scalp



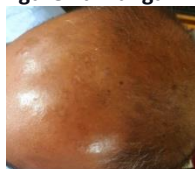

Figure 2b: Fungal infection of scalp



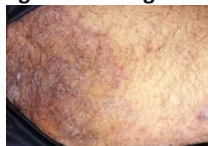

Figure 3a: Fungal infection of upper part of the thigh region.



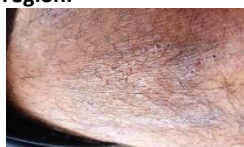

Figure 3b: Fungal infection of a thigh region.



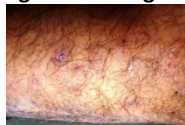

Figure 4: Fungal infection on thigh region



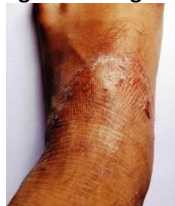

Figure 5: Fungal infection of the dorsal part of a foot.



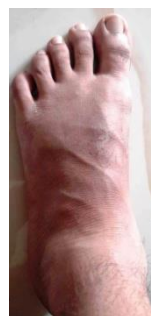

Figure 6a: Dorsal view of a foot after treatment.



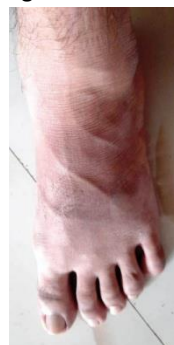

Figure 6b: Dorsal view of a foot after treatment.

Appendix 1
Sequence of events:

1	1 September 2008	Atopic dermatitis occurred in the groin region	Clobate GM cream	Temporary
2	10 July 2017	Atopic dermatitis infection re-emerged	Clobate GM cream	Temporary
3	2 February 2020	Atopic dermatitis re-emerged	Clotrimazole dusting powder (antifungal, antibacterial)	Temporary
4	18 June 2020	Atopic dermatitis re-emerged	1. Candid-B (Clotrimazole and Beclomethasone) 2. Quadri Derm RF Cream	Weak recovery
5	8 October 2020	Atopic dermatitis re-emerged	Luliconaz Cream	Weak recovery
6	5 March 2022	Atopic dermatitis re-emerged	1. Benzoic acid with salicylic acid ointment 2. Amorolfine Cream 0.25% w/v 3. Itraconazole Capsule BP-50 mg 4. Foristal	Weak recovery
7	16 September 2022	Atopic dermatitis re-emerged	Dermifold Cream	No effect
8	6 October 2022	Atopic dermatitis re-emerged	Candid dusting powder	No Effect
9	8 October 2022	The foot of patient was treated by lotion	Ringozone	Mild Recovery
10	15 October 2022	Patient continued application of a lotion	Ringozone	Strong recovery
11	18 October 2022	Patient continued application of a lotion	Ringozone	Atopic dermatitis successfully treated (figure 6a, 6b).